

PULP VOLUME CHANGES AFTER ROOT CANAL PREPARATION WITH THREE SINGLE NICKEL TITANIUM FILES USING CONE BEAM COMPUTED TOMOGRAPHY: A RANDOMIZED CLINICAL TRIAL

Hayam Y. Hassan^{*}, Mai Hamdy^{*}, Noha O. Issa^{**}, Elham I. Elshabory^{***}, *and* Ahmed Negm^{****}

ABSTRACT

Background: Single nickel-titanium (NiTi) files have been introduced in the endodontic market and used as only one instrument in various cases to prepare the entire root canal.

Aim: changes in pulp volume in root canals of mandibular molar teeth were determined using cone-beam computed tomography (CBCT) after root canal preparation using three different single NiTi files (Reciproc Blue, XP-endo Shaper, and One-Shape).

Materials & Methods: This trial included forty-five patients have first mandibular molars with a mesiobuccal canal curvature range of (25-35°), and distal oval canals. They were then allocated into three equal groups corresponding to the type of files used in the root canal instrumentation (Reciproc Blue, XP-endo Shaper, and One-Shape). Pre- and post-instrumentation scans were performed to match the pulp volumes from CBCT images. One-way ANOVA was used to identify possible differences in canals among groups corresponding to the instrumentation.

Results: There was a significant difference in the volume change in the distal canals between the groups (D). There was no significant difference in the volume change between the mesiobuccal (MB) and mesiolingual (ML) canals. For the distal canal, there was a significant difference between XP-endo Shaper and Reciroc Blue (p=.008) and between XP-endo Shaper and One-Shape (p=.001). However, no significant difference in volume change was noted between the Reciroc Blue and One-Shape.

Conclusion: The Reciproc Blue, XP-endo-Shaper and One-Shape files were equally effective in shaping the radicular part of mesial canals, XP-endo Shaper was more effective in shaping oval distal canals than Reciproc Blue, and One-Shape.

Keywords: CBCT, Pulp volume, Root canal preparation

Article is licensed under a Creative Commons Attribution 4.0 International License

^{*} Associate Professor, Endodontic Department, Faculty of Dentistry, Suez Canal University, Ismailia, Egypt, Egypt.

^{**} Associate Professor, Oral and Maxillofacial Radiology Department, Faculty of Oral and Dental Medicine, Cairo University, Giza, Egypt.

^{***} Associated Professor, Endodontic Department, Faculty of Dentistry, October University for Modern Sciences and Arts (MSA), Giza, Egypt.

^{****} Associate Professor of Endodontic, Faculty of Dentistry, New Giza University, Giza, Egypt.

INTRODUCTION

Endodontic treatment is built on chemomechanical preparation and obturation of the radicular root canal system ⁽¹⁾. After preparation, the root canal may gain a uniform funnel-tapering shape by preserving its unique outline ⁽²⁾. In addition, these goals are frequently challenging to achieve because of canal curvatures and unpredictable root canal anatomy ⁽³⁾.

At 2011 the first initiation of the Reciproc system that gives approval for use one single-file nickeltitanium (NiTi) in endodontic practice ⁽⁴⁾. The files of this system are the only instruments used to prepare root canals in various cases ^(5,6).

Reciproc Blue system maybe in the right place to form a novel invention of single reciprocating file. Its fabrication is achieved by heat treatment of M-Wire, which modifies the molecular structure of the file to increase its flexibility ⁽⁷⁾. The file has S-shaped cross-section, including a non-cutting tip and two cutting edges. Therefore, this unique design is required to increase flexibility, cyclic fatigue resistance, and surface microhardness ⁽⁸⁾.

XP-endo Shaper (XPS) (30/.01) is also one file constructed from MaxWire alloy that permits the instrument to modify its phase according to temperature changes. At 20 °C, XPS revealed the martensitic phase. At the body temperature inside the canal, XPS changed to an austenitic phase. Booster tip with six cutting edges. Root canal instrumentation began with a glide path of at least a #15 K file. The booster tip design enabled the XPS instrument to progressively shape the canal, reaching a size of $30/.04^{(9)}$.

One-Shape file operates with a constant rotational movement that provides higher cutting efficacy. This single file has a varying cross-section along its blade. Electropolishing may increase file flexibility ⁽¹⁰⁾. One-Shape file also has anti-breakage control, which improves its fracture strength. This flle has a tip size of ISO 25/.06, varying pitch, and a safe non-cutting tip ⁽¹¹⁾.

Cone-beam computed tomography (CBCT) performs san important role in the field of dentistry. It can be used for various purposes including diagnosis, treatment, and follow-up. Axial, coronal, and sagittal CBCT sections can be used to measure pulpal dimensions. By reformatting and segmenting CBCT images, volume changes in the pulp can be precisely and correctly measured ⁽¹²⁾.

The goal of this study was to assess changes in pulp volume after preparation with three different single NiTi files (Reciproc Blue, XP-endo Shaper, and One-Shape) using CBCT.

METHODS

Patients Selection

This study was achieved at the Department of Endodontics, Faculty of Dentistry, Suez Canal University, and approved by the Faculty of Dentistry Human Research Ethics Committee (Approval No. 210/2019).

Subjects were selected from a group of healthy patient's age range from 30 to 45 years who required root canal treatment (RCT) of permanent mandibular first molars. The clinical procedures, study purpose, and benefits/risks of the procedures were explained to each patient. Prior to the start of the treatment, each patient signed a written informed consent form.

- The inclusion criteria

The mandibular arch of all patients was scanned using CBCT to include the mandibular first molars, which were diagnosed with symptomatic irreversible pulpits. These molars had completely formed apices and mesial roots with two separate orifices that terminated in two separate foramina (type IV Vertucci canal configuration). Mesial canal curvature ranged between 25° and 35° according to Schneider's technique ⁽¹³⁾. When the buccolingual maximum diameter, measured 5 mm from the root apex, was twice as large as the mesiodistal maximum diameter, the distal root canal was considered oval ⁽¹⁴⁾.

- The exclusion criteria

Pregnant women, immunocompromised patients, patients with complicated systemic diseases, teeth requiring post and core, calcified root canals, nonrestorable teeth, mobile molars, existence of a sinus tract, swelling of soft tissues, and radiographic appearance of internal or external resorption were excluded.

Root canal preparation

All patients had a single endodontist who took their dental and medical history, performed the clinical examination, and achieved the RCT procedures. (Leica Microsystems, Wetzlar, Germany). Molar teeth were anesthetized with 4% articaine HCl and 1:200,000 adrenaline (Septodont, Novocol Pharmaceutical, Canada, Cambridge, ON, Canada). A rubber dam was used to keep the teeth isolated with a rubber dam and clamps were wiped with 2% chlorhexidine (Consepsis V, Ultradent Products, South Jordan, UT, USA).

A sterile high-speed tungsten carbide bur was used to prepare the initial access cavity (Dentsply, Maillefer) under copious amounts of water-cooling. A sterile Endo-Z bur (Dentsply, Maillefer) was used to open the pulp chamber.

The working length of each root canal was verified using an electronic apex locator (Raypex 6 (Munich, Germany). The lip clip was secured to the patient's lip, and the apex locator electrode was connected to a stainless-steel ISO #15 K file inside the root canal. As long as the Raypex 6 display showed the apical foramen, the file was subtracted 0.5 mm from this measurement to obtain the actual working length (AWL).

Root canal instrumentation was achieved by one operator, strictly following the instructions of manufacturers for the three main instruments using a VDW silver endomotor (VDW GmbH, Munish, Germany). All patients were randomly and equally allocated into three groups corresponding to the single file used in the root canal instrumentation (n=15). First, a Proglider file (Dentsply Maillefer; Ballaigues, Switzerland) provided a mechanical glide path. During root canal preparation, an ISO #15 K file was used for frequent recapitulation and 2.5% sodium hypochlorite irrigation was applied after each instrument with a side-vented needle gauge #30. Glyde was used as a lubricant (Dentsply, Maillefer).

1. Reciproc Blue

Reciproc Blue (25/.08)(RPC Blue: VDW, Munich, Germany) was operated in a reciprocating working motion (150°/30° clockwise/ counterclockwise) generated by a torque- controlled electric motor with a 6:1 contra-angle hand piece. A slow in-and-out pecking motion with an amplitude of less than 3 mm was used. After obtaining three peaks, the instrument flutes were cleaned. The instrument was removed after navigating the canal's working length and freely rotated. Each file was used to prepare four canals, corresponding to a single use.

2. XP-endo Shaper (XPS)

XP-endo Shaper (30/0.01) (FKG Dentaire SA, La Chaux-de-Fonds, Switzerland) was operated at 1000 rpm and 1 Ncm torque, using a single instrument per canal. The file was also used in three cycles, each consisting of 10 in-and-out motions with an amplitude of 3–4 mm to reach the working length.

3. One-Shape

One-Shape instrument (25/.06) (Micro Mega, Besancon, France) was set to 350 rpm and 5 Ncm.

This file operates on the basis of three distinct cross-section zones, the first of which has a variable design with 3-cutting edge, the second of which has a cross-section that subsequently transforms from three to two cutting edges, and the third has two cutting edges. This resulted in high cutting action in the three zones of the canal.

CBCT Scanning

CBCT scans were taken (i) before inclusion of the patient in the trial and before initial root canal instrumentation and (ii) after root canal instrumentation. The raw DICOM dataset obtained from the CBCT machine (Scanora 3D Soredex, Helsinki, Finland) was initiated using a special third-party software (Ondemand 3D, Seoul, South Korea) for secondary reestablishment.

The CBCT machine used in this study was characterized as follows. The detector of this machine was composed of CMOS flat panel with isotropic voxel size 0.25 mm. The arches were scanned using X-ray tube retain a current intensity 16 mA, Kilo voltage 85 Kvp and a focal spot size 0.5 mm with target angle 5 degrees. The scanning time was 10 s of pulsed exposure, resulting in an effective exposure time of 2.5 seconds to scan a field of view (FOV) of 7.5 cm height x 14.5 cm and width x 14.5 cm depth. The FOV was adjusted using three guided laser light beams that centralize the area The results obtained from the datasets were compared to each other, and images were acquired in a process called "image acquisition" on a computer connected to the cone beam machine where these images are called "basis images".

The basis images were then transferred to the secondary workstation to a special software (Scanora 4.2, Sorredex Finland) through a network where the "Image reconstruction" was carried out. Image reconstruction was performed using a thirdparty software (Ondemand3D ver.1.0.9, Cybermed, Korea). ITK-SNAP® software was used to assess the volume. All DICOM images were imported into the open-source software ITKSNAP® 2.4 (http://www. itksnap.org/pmwiki/pmwiki.php). To eliminate air, crowns, and other roots outside the region of interest (ROI) and achieve faster segmentation, the active contour (snake) segmentation mode was used. The pre-segmentation mode was called "Thresholding," and the root canal segmentation threshold was fixed between "1024" and "1200" Following segmentation, 0.4 mm radius bubbles were placed inside the "white" area, which represents multiple root canal spots, and contour evolution was performed ⁽¹⁵⁻¹⁸⁾.

Following the completion of the segmentation process, the software generated a three-dimensional (3D) model as well as a table displaying the volume of this structure in mm3, which was calculated.

The software tool was used to outline the ROI, isolating the root canals of the teeth to investigate each mandibular first molar canal separately, distal, mesiolingual, and mesiobuccal canal at a time, using multiplanar reconstruction (MPR) axial, coronal, and sagittal planes. Using a semiautomatic tool (Fig. 1). The images were evaluated by three dentomaxillofacial radiologists with a minimum of 10 years of experience. All the radiologists were blinded for the type of files used at the time of evaluation.

Statistical analysis

Thedatawereparametric and normally distributed, as demonstrated by the Shapiro-Wilk normality test. Bar charts are graphical representations of the data. One-way ANOVA was used to identify possible differences in canals among groups (Reciroc Blue, XP-endo shaper, and One-Shape), supported by multiple comparisons (post-hoc test) between each of the two groups using Bonferroni correction, if significant differences were found. SPSS statistical package for social science version 25 (SPSS Inc.,

(3899)

Chicago, IL, USA) was used for data analysis. P was considered significant if it was less than 0.05 with a 95% confidence interval.

RESULTS

A summary of the ANOVA results between the groups in different canals is showed in Table (1). Only in the distal canal there was a significant difference in volume change between the groups (D). Volume changes in mesiobuccal (MB) and mesiolingual (ML) canals were not significantly different.

Descriptive statistics, including the mean and standard deviation of pulp volume changes in each group in different canals, are shown in Table 2. Multiple comparisons of volume changes between the groups are shown in Table (2) and Fig (2). For the distal canal, there was a significant difference between XP-endo Shaper and Reciroc Blue (p=.008) and between XP-endo Shaper and One-Shape (p=.001). However, no significant difference in the volume change was recorded between Reciroc Blue and One-Shape.

TABLE (1) Summary of ANOVA between groups at different canals.

		Sum of Squares	Mean Square	F	P-value
MB canal	Between Groups	.421	.211	501	.629
	Within Groups	2.524	.421	501	
ML canal	Between Groups	1.122	.561	(17	.571
	Within Groups	5.454	.909	617	
D canal	Between Groups	20.649	10.325	10.1(2	.003*
	Within Groups	3.411	.568	- 18.163	

*p is significant at 5%.

TABLE (2) Comparison of volume change between groups at different canals.

	MB canal		ML canal		D canal	
	Mean	SD	Mean	SD	Mean	SD
	2.92	1.01	3.50	1.49	5.74	1.03
XP-endo Shaper	Α		Α		Α	
	2.93	.45	2.70	.67	2.74	.51
Reciroc Blue	Α		Α		В	
	2.47	.17	2.82	.23	2.35	.62
One-Shape	Α		Α		В	
One Way ANOVA	.629		.571		.003*	
(p value)						

*p is significant at 5%. Different letters denote significant difference between each 2 groups (Bonferroni test <.05). Similar letters denote no-significant difference between each 2 groups (Bonferroni test >.05)

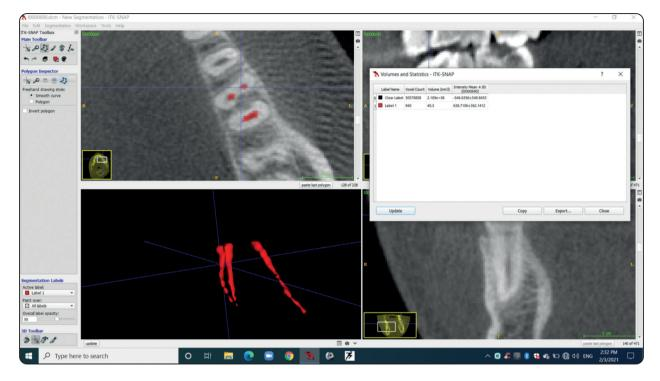

Fig. (1): The software tool used to delineate the region of interest (ROI), isolating root canal of the teeth to be investigated mandibular first molar each canal separately.

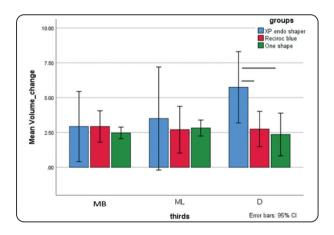

Fig (2): Comparison of volume change between each 2 groups at different canals. Line connecting bars indicate significant difference between each 2 groups.

DISCUSSION

In dental practice, the quality of the instruments used for the treatment of molars is important ⁽¹⁹⁾. This study evaluated the pulp volume changes in the root canals of mandibular molar teeth after preparation with three different single NiTi files (Reciproc Blue, XP-endo Shaper, and One-Shape) using CBCT.

The degree of root canal curvature, shape, preservation of the coronal structure, working diameter, root thickness, and presence or absence of pathological lesions related to the roots must be considered when choosing a file system for proper preparation of the root canal ⁽²⁰⁾.

The mandibular first molar was chosen for its anatomy, in which the mesial canals, MB, and ML exhibited considerable curvature. The tool was subjected to repetitive stress when a single instrument is used to prepare the root canal. A combination of anatomical factors and instrument stress can result in distortion ⁽²¹⁾.

In addition, the distal roots of mandibular molars and root canals with distal oval-shaped cross sections present a distinct issue ⁽²²⁾. According to existing knowledge, the preparation of such canals leaves some canal surfaces unaffected ⁽²³⁾.

Several studies have compared the pulp volume of various instruments; however, these studies compared variations based on the use of canals with more intricate anatomies rather than variations in the preparation procedure, as in the current study ⁽²⁴⁾.

The application of CBCT scans for pulp volume measurement has great benefits compared to 2D techniques, as CBCT is a simple technique that offers an objective criterion and is valid for a wide range of subjects or specimens with no need for tooth extraction or tooth sectioning ⁽²⁵⁾.

When using automated instruments for root canal preparation, a glide path must be created to allow the instrument to slide into the canal, thereby decreasing the tension and torsion effects on the rotary instrument a Proglider file was used ⁽²⁶⁾.

In this study, there was no significant difference in pulp volume changes in the ML and MB canals between the groups, regarding D canal there was a significant difference in the D canal between the groups. XP-endo Shaper showed significant high pulp volume changes in oval D canals than Reciproc Blue, and One-Shape. These results were consistent with those reported by Smidar et al. ⁽²⁷⁾ and Poly et al. ⁽²⁸⁾.

The benefits of using NiTi instruments for root canal preparation have been well established. Nonetheless, the cutting ability depends on many parameters, including cross-sectional design, debris elimination capability, helical and rake angles, metallurgical qualities, and instrument surface treatment. The cutting efficiency of an instrument depends on the main features of the cutting edges that form the active part of the instrument, which is defined as the spacing between two edges, helix, and cutting angles that form the depth of the grooves and orientation of the edges ^(29, 30).

All the used files were equally effective in shaping the radicular part of mesial canals, as

reported by Adıguzel and Tufenkci⁽³¹⁾ the Reciproc Blue file specific qualities were due to the heat treatment utilized throughout the fabrication process that altered their molecular structure and increased its strengthened and flexibility.

Because of the varied cross sections along the length of the file, one-shape files for curved canals enable greater cutting activity around the three zones of the root canal. In addition, owing to its high cutting efficiency and suppleness, it improves apical advancement, which is in agreement with the results of Dhingra et al. ⁽³²⁾.

The equilateral triangular cross-section of the XP-endo Shaper facilitated instrumentation of irregular canal walls and improved irrigation in the apical area of the canal. The XP-endo Shaper instrument had a consistent cutting action. Its frequent contraction and expansion inside the canal might aid in dislodging pulp remains, which may be due to file expansion leading to improved cutting ⁽³³⁾.

However, some studies have shown no significant difference in the preparation of oval canals using XP-endo Shaper ^(34, 35).

One of the study's limitations was the small number of included subject, and the available CBCT machine model with isotropic voxel size 0.25 mm was used.

Further studies should be conducted with larger sample sizes and a combination of files to improve the shaping of the oval-shaped canals.

CONCLUSION

The Reciproc Blue, XP-endo Shaper and One-Shape systems were equally effective in shaping the radicular part of mesial canals, XP-endo Shaper was more effective in shaping oval distal canals than Reciproc Blue, and One-Shape.

ACKNOWLEDGMENTS

This study was supported by Suez Canal University and the Department of Endodontics. The authors declare no potential conflicts of interest with respect to the authorship and/or publication of this article.

Conflicts of interest

The authors declare no conflicts on interest in relation to this study.

REFERENCES

- Estrela C, Bueno MR, Sousa-Neto MD, Pécora JD. Method for determination of root curvature radius using conebeam computed tomography images. Braz Dent J. 2008; 19:114-8.
- Schilder H. Cleaning and shaping the root canal. Dent Clin N Am. 1974; 18:269-96.
- Garala M, Kuttler S, Hardigan P, Steiner-Carmi R, Dorn S. A comparison of the minimum canal wall thickness remaining following preparation using two nickel-titanium rotary systems. Int Endod J. 2003; 36:636-42.
- Adıgüzel M, Capar ID. Comparison of cyclic fatigue resistance of WaveOne and WaveOne Gold small, primary, and large instruments. J Endod. 2017; 43:623-7.
- Topçuoğlu HS, Topçuoğlu G. Cyclic fatigue resistance of Reciproc Blue and Reciproc files in an s-shaped canal. J Endod. 2017; 43:1679-82.
- Keskin C, Inan U, Demiral M, Keleş A. Cyclic fatigue resistance of Reciproc Blue, Reciproc, and WaveOne Gold reciprocating instruments. J Endod. 2017; 43:1360-3.
- Bago I, Suk M, Kati M, D. Gabri D, Ani I. Comparison of the effectiveness of various rotary and reciprocating systems with different surface treatments to remove guttapercha and an epoxy resin-based sealer from straight root canals. Int Endod J. 2019; 52: 105-13.
- Lopes HP, Elias CN, Vieira MV, Siqueira JF, Mangelli M, Lopes WS. Fatigue life of Reciproc and Mtwo instruments subjected to static and dynamic tests. J Endod. 2013; 39:693-6.
- Elnaghy AM, Elsaka SE. Torsional resistance of XP-endo Shaper at body temperature compared with several nickel-

titanium rotary instruments. Int Endod J. 2018; 51: 572-576.

- Dhingra A, Ruhal N, Miglani A. Evaluation of single file systems Reciproc, Oneshape, and WaveOne using cone beam computed tomography-an in vitro study. J Clin Diu agn Res. 2015; 9: 30- 4
- Karova E, Topalova-Pirinska S. Instrument life of two rotary NiTi single-file techniques with reciprocating and continuous rotation used in curved canals after a glide path creation. Journal of IMAB–Annual Proceeding. 2014; 20: 494–499.
- Açıklar Kavas A, Tümen EC. Volumetric pulp chambers measurements in mandibular and maxillary permanent first molar using cone-beam computed tomography by age and gender. Int Dent Res. 2019; 9: 30-40.
- Schneider SW. A comparison of canal preparations in straight and curved root canals. Oral Surg. Oral Med. Oral Pathol. 1971; 32:271-5.
- Crozeta BM, Silva-Sousa YT, Leoni GB, Mazzi-Chaves JF, Fantinato T, Baratto-Filho F et al.. Micro-computed tomography study of filling material removal from ovalshaped canals by using rotary, reciprocating, and adaptive motion systems. J Endod. 2016; 42:793-7.
- 15. Junior EO, Rodrigues R, Araújo E, Gomes JP, Costa A, da Silva PH et al. Volume measurement of mandibular teeth pulp chamber as a prediction tool of gender and ethnicity in a Brazilian population. Braz Dent Sci. 2021; 24:1-6.
- Shaikh SY, Shaikh SS. Direct linear measurement of root dentin thickness and dentin volume changes with post space preparation: a cone-beam computed tomography study. Contemp Clin Dent. 2018; 9:77-82.
- Yushkevich PA, Piven J, Hazlett HC, Smith RG, Ho S, Gee JC, Gerig G. User-guided 3D active contour segmentation of anatomical structures: significantly improved efficiency and reliability. Neuroimage. 2006; 31:1116–28
- Ge ZP, Yang P, Li G, Zhang JZ, Ma XC. Age estimation based on pulp cavity/chamber volume of 13 types of tooth from cone beam computed tomography images. Int J Legal Med. 2016; 13:1159-67.
- Alberton CS, Tomazinho FSF, Calefi PS, Duarte MAH, Vivan RR, Baratto-Filho F. Influence of the preparation order in four-canal maxillary molars with WaveOne Gold system. J Endod. 2020; 46:1291-6.
- 20. Huang Z, Quan J, Liu J, Zhang W, Zhang X, Hu X. A mi-

crocomputed tomography evaluation of the shaping ability of three thermally-treated nickel-titanium rotary file systems in curved canals. J Int Med Res. 2019; 47:325-34.

- Sherwani OA, Kumar A, Tewari RK, Mishra SK, Andrabi SM, Alam S. Frequency of middle mesial canals in mandibular first molars in North Indian population - An in vivo study. Saudi Endod J. 2016;6:66-70
- Peters OA, Laib A, Rüegsegger P, Barbakow F. Three-dimensional analysis of root canal geometry by high-resolution computed tomography. J Dent Res. 2000; 79:1405-9.
- Siqueira Junior JF, Rôças IDN, Marceliano-Alves MF, Pérez AR, Ricucci D. Unprepared root canal surface areas: causes, clinical implications, and therapeutic strategies. Braz Oral Res. 2018; 32: 1-18.
- Faisal I, Saif R, Alsulaiman M, Natto ZS. Shaping ability of 2Shape and NeoNiTi rotary instruments in preparation of curved canals using micro-computed tomography. BMC Oral Health. 2021; 21:595.
- 25. Boquete-Castro A, Lopez AP, Martins AS, Lorenzo AS, Perez PR. Applications and advantages of the use of conebeam computed tomography in endodontics: An updated literature review. Saudi Endod J. 2022;12:168-74
- 26. Zheng L, Ji X, Li C, Zuo L, Wei X. Comparison of glide paths created with K-files, PathFiles, and the ProGlider file, and their effects on subsequent WaveOne preparation in curved canals. BMC Oral Health. 2018; 18:152
- Simdar N, Bashardoust N, Jahangir M. Comparison of the cleaning efficacy of XP-endo Shaper and Mtwo rotary files in oval-shaped canals. Dent Res J. 2021; 18:107.
- 28. Poly A, Marques F, Moura Sassone L, Karabucak B. The shaping ability of WaveOne Gold, TRUShape and

XP-endo Shaper systems in oval-shaped distal canals of mandibular molars: A microcomputed tomographic analysis. Int Endod J. 2021; 54:2300-6.

- Mourad AE, Hayam HY, Khalefa MM: Comparison of cross-section changes and cleaning of curved canals prepared by different systems. Egypt Dent J. 2016; 62:1341-8.
- Hashem AAR, Ghoneim AG, Lutfy RA, Foda MY, Omar GAF. Geometric analysis of root canals prepared by four rotary NiTi shaping systems. J Endod. 2012; 38:996-1000.
- Adıguzel M, Tufenkci P. Comparison of the ability of Reciproc and Reciproc Blue instruments to reach the full working length with or without glide path preparation. Restor Dent Endod. 2018; 43(4):e41.
- Dhingra A, Ruhal N, Miglani A. Evaluation of Single File Systems Reciproc, Oneshape, and WaveOne using Cone Beam Computed Tomography -An in Vitro Study. Journal of clinical and diagnostic research: JCDR. 2015; 9:30–34.
- 33. Lacerda M, Perez AR, Neves M, Gonc, alves LS, Siqueira Jr. Cleaning and shaping oval canals with 3 instrumentation systems: a correlative micro–computed tomographic and histologic study. J Endod. 2017; 43:1878-84
- Marques JLC, Freire LG, Scardini IL, Vieira BR, de Sousa FB, Dos Santos M. Shaping efficiency of XP-endo shaper and Mtwo instruments in long oval root canals: A micro-CT study. Aust Endod J 2021; 47:624-30.
- 35. Velozo C, Silva S, Almeida A, Romeiro K, Vieira B, Dantas H et al. Shaping ability of XP-endo Shaper and Pro-Taper Next in long oval-shaped canals: a micro-computed tomography study. Int Endod J. 2020; 53:998-1006.