

INVESTIGATION OF ROOT CANAL ANATOMY OF MANDIBULAR PERMANENT CANINE IN EGYPTIAN SUBPOPULATION: A CONE-BEAM COMPUTED TOMOGRAPHY STUDY

Nasr Hashem^{*} *and* Nelly Abdelsalam^{*}

ABSTRACT

Introduction: The aim of this study was to investigate the root and root canal anatomy of mandibular canine in Egyptian subpopulation.

Methods: 1000 CBCT scans of completely erupted mandibular permanent canines were acquired from Egyptian patients, The number and percentages of roots, canals, and types of canal morphology were then examined in teeth utilizing Vertucci's classification.

Results: the percentage for mandibular canine with two roots was very small (1.2%), the percentages for a two root canals mandibular canine was 21%, Vertucci type V recorded the highest percentage (7.8%), followed by type II (6.6%), then type IV(4.9%) and the least percentage configuration was type III (1.7%).

Conclusion: Different studies on different population and even on the same populations yielded variable results, therefore the existence of all possibilities for extra roots and extra canals should be always kept in mind. CBCT scan is a must in any case with suspected unusual anatomy, to avoid any mishaps.

Clinical implications: Even though one root mandibular canine with Vertucci type I recorded the highest prevalence, two rooted mandibular canine and one root with two root canals does occur and should be considered during root canal treatment of this tooth.

KEY WORDS: root canal anatomy, mandibular canine, CBCT, Egyptian subpopulation.

INTRODUCTION

Human teeth have a vast range of forms and anatomical configurations that are closely linked to genetic aspects, ethnicity, and geographical origin¹. It is critical to understand the internal morphology of all teeth, as many roots with very simple exterior surfaces may conceal a more complex root canal structure. Therefore, in order to attain effective

Article is licensed under a Creative Commons Attribution 4.0 International License

^{*} Assistant Professor of Endodontics, Faculty of Dentistry, Suez Canal University, Ismailia, Egypt.

results, comprehensive thorough knowledge of the complexity of tooth anatomy and root canal system morphology is crucial to achieve successful root canal debriding, shaping, and filling during endodontic treatment². Indeed, a lack of awareness of the three-dimensional (3D) root canal system morphology can lead to an inability to recognize or treat all root canals, jeopardizing comprehensive pulp removal and thorough disinfection, and

ultimately leading to treatment failure³.

For the examination of internal root canal anatomy of teeth, practitioners typically rely on intraoral radiographs, which only offer a twodimensional representation of a three-dimensional object and are also known to have several drawbacks such film distortion and superimposition⁴. Numerous approaches, such as tooth clearing and staining techniques, tooth sectioning, and microscopic viewing, have all been employed for the analysis of root canal anatomy over the past years⁵. All of these invasive techniques are only used for in vitro investigations on extracted teeth. Recently, research on root canal morphology have used micro computed tomography (micro-CT), which offers amazing internal anatomical imaging and reproduction⁶. Indeed, Micro-CT itself is only suitable for lab research due to the high radiation dose and therefore is not appropriate for daily endodontics or studies which aim to assess differences in root canal morphologies among different populations of different ethnicities, also it requires a very long processing time which limits the inclusion of a large sample size required for prevalence studies⁷. Cone beam computed tomography (CBCT) instead, is a precise non-invasive radiographic machine for assessment of the external and internal anatomy of the jaw and teeth in three planes without artifacts of the overlying anatomical structures. It offers numerous advantages, including lower radiation exposure when compared to conventional or medical CT, greater accuracy than standard 2D radiography, better picture resolution, automated image processing and documentation, and ergonomics⁸.

Permanent mandibular canines usually have a single root and a single canal. However, there is variation in canal anatomy, with additional canals or roots in the mandibular canine located in the buccal and lingual orientations, with diverse canal configurations that can vary greatly depending on ethnicity, race, and gender⁹. If a second canal is present, the success of the endodontic procedure will be compromised by negligence to locate, debride, and seal it. As a result, improper management of the second canal, which is typically the lingual canal, is one of the leading causes of endodontic treatment failure in the mandibular canine¹⁰. Several studies in various populations have shown that there are many variations in the predominance of the two canals in mandibular canines. Therefore, the purpose of this study was to use cone beam computed tomography (CBCT) to document the in vivo prevalence of the number of roots, root canals, and root canal morphology according to vertucci classification for mandibular canines in an Egyptian subpopulation.

MATERIALS AND METHODS

This research was approved by the research ethics committee at Suez Canal University(666/2023).

Overall,1000 CBCT scans of completely erupted mandibular permanent canines were acquired from Egyptian patients (619 men and 381 women) who visited the Suez Canal University Faculty of Dentistry in Ismailia, Egypt, between 2020 and 2023. For a variety of dental treatment plans (orthodontics, endodontics, surgery, and implant). The patient's age ranged from 18y to 74y.

The exclusion criteria for teeth were previously treated root canals, calcification, internal or external resorption, caries or restoration, intracanal post, and distorted CBCT images.

For image assessment using CBCT, CS9300 3D digital imaging system was used. Technical specifications were as follows: voxel size was 75–600 μ m, with small or large field of view (FOVs), the slice thickness was 0.2mm viewed from the coronal to apical region, and the exposure time was 3–15

seconds according to the manufacture (Carestream Dental LLC, USA).

The number of roots, canals, and types of canal morphology were then examined in teeth utilizing Vertucci's classification¹¹:

Type I: From the pulp chamber to the apex, a single canal extends.

Type II: After leaving the pulp chamber on their own, two independent canals combine to exit as a single canal.

Type III: One canal exits the pulp chamber, splits into two within the root, then reunites to exit as a single canal.

Type IV: Two unique canals emerge from the pulp chamber as two distinct canals.

Type V: One canal exits the pulp chamber and splits into two distinct canals before emerging from the body of the root.

Type VI: Two canals split apart after joining

within the body of the root and exiting as two separate canals.

Type VII: A single canal emerges from the pulp chamber, splits, reunites, and then redivides to form two distinct canals.

Type VIII: 3 distinct canals emerge from the pulp chamber as three independent canals.

RESULTS

Data were collected and arranged according to each type of Vertucci classification. The percentage for the number of roots and types of root canals were recorded. Single rooted mandibular canine recorded 98.8%, while two rooted canine recorded 1.2%. Regarding the number of canals within one root according to Vertucci, Type I revealed 79%, and 21% for the two canalled mandibular canine represented as type V 7.8%, type II 6.6%, type III 1.7% and type IV 4.9%. **Tables (1-3) & Figures (1-5).**

TABLE (1) Showing the number/percentage of roots in mandibular canine

| Total of 1000 patients — | One Root | Two Roots |
|--------------------------|-------------|-----------|
| | 988 (98.8%) | 12 (1.2%) |

TABLE (2) Showing Root canal configuration of mandibular canine

| Canal type (Vertucci) | Numbers/1000 | Percentage |
|-----------------------|--------------|------------|
| Ι | 790 | 79% |
| П | 66 | 6.6% |
| III | 17 | 1.7% |
| IV | 49 | 4.9% |
| V | 78 | 7.8% |
| Total | 1000 | 100 % |

TABLE (3) Showing the number/percentage of Female/Male in this study

| Total of 1000 patients | Female | Male |
|------------------------|--------|------|
| | 619 | 381 |

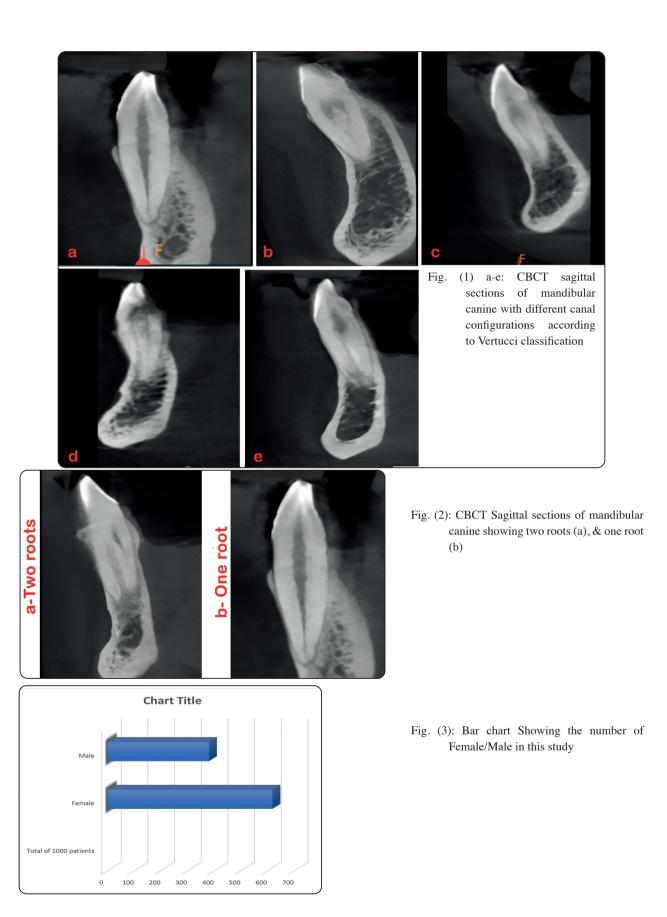

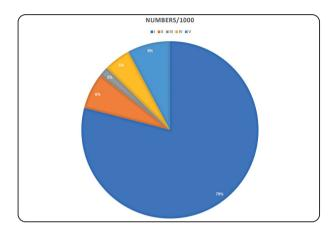

Fig. (4) pie chart showing percentage of different Root canal configurations of mandibular canine

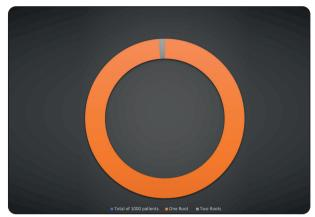

Fig. (5) bar chart showing the number of roots in mandibular canine

DISCUSSION

External and internal root canal anatomy of teeth is one of the complex structures of the human body, the same tooth represents different internal anatomical configuration with variable percentages. The prevalence of certain root canal configuration seems to be similar among people of the same ethnicity¹². Thorough recognition of all the possible configurations of root canal anatomy specific for each tooth is the cornerstone for achieving successful root canal treatment. Missed lingual canal is a common cause of failure of root canal treatment of mandibular canine ¹³, as the second lingual canal is usually a narrow slit lying under the lingual shoulder, therefore a proper lingual extension is a must to gain access to this canal¹⁴.

The prevalence of two roots in mandibular canine in Egyptian subpopulation in the current investigation was very small (1.2%), which is comparable to other studies on different ethnicities : 2.6% in Saudi Arabian subopulation¹⁵, 2.8% in a Portuguese study¹⁶, 1.2% in Malaysian study¹⁷, 1.3% in Iranian study¹⁸, 0.8% in Chinese subpopulation¹⁹, and 1.7% in Indian subpopulation²⁰. While a North American study reported 100% for one root mandibular canines²¹

Mandibular canines were mostly taken for granted as one canal before the wide spread of CBCT and the presence of a second canal was the odd, and cases with two canals were most often published as case reports²². CBCT is a reliable noninvasive tool for identification of the complex root canal anatomy as it allows three-dimensional visualization of the tooth in sections which is highly correlated to histological tooth sections²³.

The results of the current investigation demonstrated a relatively high percentage 21% for an overall two-root canals anatomy in mandibular canines in this Egyptian subpopulation compared to other CBCT studies on different populations, where a study on 200 Iranian subjects showed overall 2.4% for a second canal²⁴& 10.3% in 300 Iranian subjects¹⁸, another study on 2828 Turkish subpopulation had a $6.1\%^{25}$, while martin et al 2018^{26} disclosed 9.8%in a Portuguese study with sample size 670 with similar percentage of 9.5% in a Brazilian study by Silva et al., 2016²⁷ & 10.9% in another Brazilian study²⁸, 22.2% in Iraqi 1794 subpopulation²⁹. In a micro-Ct Swiss German study on 101 mandibular canines of which 98 single rooted mandibular canines had 7.84% two canals and 3 teeth had two roots³⁰, 4.3% in 592 Saudi subpopulation³¹ and 2.52% in another 952 Saudi subpopulation³², 10.2% in 697 Saudi subpopulation³³, 15% in 259 north American sub population²¹. 4.9% of 411 Malaysian subpopulation¹⁷ & 9.3% in1702 Malaysian subpopulation³⁴. However, a study on a Brazilian subpopulation showed 22% for a second canal in mandibular canine³⁵ and another study on Georgian populations reported 31.8% for a second canal³⁶.

Two root canals in one root can exist with different configuration which requires special attention from the operator, as the two canals can start the journey inside the root canal at the floor of the pulp chamber from one or two orifices and can exit the root from one or two foramina, the percentage of different configurations in the current study according to vertucci classification was the greatest for type V (7.8%), followed by type II (6.6%), then type IV(4.9%) and the least percentage configuration was type III (1.7%). This comes in harmony with polish37, Serbian38, Iranian24, and Iraqi³⁹ studies, in which each population respectively recorded the highest percentage for type V. On the other hand, Type V was the least in a study on Syrian population⁴⁰, and in other studies on Indian⁴¹, Chinese¹⁹, Portuguese¹⁶,Iranian¹⁸, Malaysian³⁴, Saudi Arabian⁴² and Brazilian²⁷ populations type III recorded the highest percentage.

Studies on root canal anatomy of mandibular canine in Egyptian population is scarce, one study⁴³ examined a very small sample size (15 mandibular canines), even though they showed approximated percentage to our study for a second canal 33.3% with 13.3% for Vertucci type III, 13.3% IV and 6.7% V, this sample size cannot reflect a prevalence in a subpopulation. Another study⁴⁴ evaluated mandibular anterior teeth bilaterally in 100 patients with contradictory results to the present study as they concluded a 100% for Vertucci type I for mandibular canines with total absence of a second canal⁴⁴, this could be attributed to the sample size which is one tenth of the current study sample size.

It could be noticed that different studies on different population and even on the same populations yielded variable results, therefore the existence of all possibilities for extra roots and extra canals should be always kept in mind and not excluded even if it was not previously reported. CBCT scan is a must in any case with suspected unusual anatomy to avoid any mishaps such as missed canal, overextension, perforation and fractured instrument⁴⁵.

REFERENCES

- Cleghorn BM, Christie WH, Dong CCS. The root and root canal morphology of the human mandibular first premolar: A Literature Review. J Endod 2007; 33: 509–516.
- Sharaan M, Elrawdy A. An evaluation of maxillary molars root canal morphology using cone-beam computed tomography in an Egyptian subpopulation. Egypt dent j 2017; 63:3673-3681.
- Cantatore G, Berutti E, Castellucci A. Missed anatomy: Frequency and clinical impact. Endod Topics 2006; 15: 3–31.
- Aminsobhani M, Sadegh M, Meraji N, Razmi H, Kharazifard MJ, Meraji N. Evaluation of the root and canal morphology of mandibular permanent anterior teeth in an Iranian population by cone-beam computed tomography. J Dent (Tehran). 2013; 10:358-66.
- Kato A, Ziegler A, Utsumi M, Ohno K, Takeichi T. Threedimensional imaging of internal tooth structures: Applications in dental education. J Oral Biosci. 2016; 58: 100–111.
- Versiani MA, Pécora JD, Sousa-Neto MD. Microcomputed tomography analysis of the root canal morphology of single-rooted mandibular canines. Int Endod J 2013; 46: 800–807.
- Campioni I, Pecci R, Bedini R. Ten years of micro-CT in dentistry and maxillofacial surgery: A literature overview. Appl Sci (Switzerland). 2020; 10: 4328.
- Patel S, Dawood A, Whaites E, Pitt Ford T. New dimensions in endodontic imaging: Part 1. Conventional and alternative radiographic systems. Int Endod J. 2009; 42: 447–462.
- Martins JNR, Marques D, Leal Silva EJN, Caramês J, Mata A, Versiani MA. Influence of demographic factors on the prevalence of a second root canal in mandibular anterior teeth – a systematic review and meta-analysis of crosssectional studies using cone beam computed tomography. Arch Oral Biol. 2020; 116:104749

- Benjamin KA, Dowson J. Incidence of two root canals in human mandibular incisor teeth. Oral Surg Oral Med Oral Pathol. 1974; 38:122-128.
- 11. Vertucci FJ. Root canal anatomy of the human permanent teeth. Oral Surg Oral Med Oral Pathol 1984; 58: 589–599.
- Ahmed HMA. A critical analysis of laboratory and clinical research methods to study root and canal anatomy. Int Endod J. 2022; 55: 229–280.
- Berman LH, Hargreaves KM. Cohen's Pathways of the Pulp - Louis H. Berman, Kenneth M. Hargreaves - 12th Edition (2020) 992 pp., ISBN: 9780323673044. http:// ebooks.elsevier.com.
- 14. Vertucci FJ. Root canal morphology and its relationship to endodontic procedures. Endod Topics 2005; 10: 3–29.
- 15. Asiri AA, Alqahtani KW, Tarrosh MY, Shaiban AS, Al Shawkani HA, Alaajam WH et al. Root morphology and canal configuration of permanent canines among Saudi population: systematic review and comparison with worldwide studies. Int J Gen Med. 2022; 15: 6849–6860.
- Martins JNR, Marques D, Mata A, Caramês J. Root and root canal morphology of the permanent dentition in a Caucasian population: a cone-beam computed tomography study. Int Endod J 2017; 50: 1013–1026.
- Pan JYY, Parolia A, Chuah SR, Bhatia S, Mutalik S, Pau A. Root canal morphology of permanent teeth in a Malaysian subpopulation using cone-beam computed tomography. BMC Oral Health 2019; 19:14.
- Soleymani A, Namaryan N, Moudi E, Gholinia A. Root canal morphology of mandibular canine in an Iranian population: A CBCT assessment. Iran Endod J 2017; 12: 92–95.
- Zhengyan Y, Keke L, Fei W, Yueheng L, Zhi Z. Conebeam computed tomography study of the root and canal morphology of mandibular permanent anterior teeth in a Chongqing population. Ther Clin Risk Manag 2015; 12: 19–25.
- Raman S, Jayanth Kumar V, Kumar VJ. A cone-beam computed tomography study of the prevalence of two or more canals in mandibular anteriors in the Chennai population. J Adv Pharm Edu Res 2017;7:92-95.
- Kulkarni V, Duruel O, Ataman-Duruel ET, Tözüm MD, Nares S, Tözüm TF. In-depth morphological evaluation of tooth anatomic lengths with root canal configurations using cone beam computed tomography in North American population. J Appl Oral Sci 2020; 28: e20190103.

- 22. Ghoddusi J ZMVM. Mandibular canine with two separated canals. N Y State Dent J 2007; 73: 52–55.
- Michetti J, Maret D, Mallet JP, Diemer F. Validation of cone beam computed tomography as a tool to explore root canal anatomy. J Endod 2010; 36: 1187–1190.
- Haghanifar S, Moudi E, Bijani A, Ghanbarabadi MK. Morphologic assessment of mandibular anterior teeth root canal using CBCT. Acta Med Acad 2017; 46: 85–93.
- Kayaoglu G, Peker I, Gumusok M, Sarikir C, Kayadugun A, Ucok O. Root and canal symmetry in the mandibular anterior teeth of patients attending a dental clinic: CBCT study. Braz Oral Res 2015; 29: 1–7.
- Martins JNR MDFHCJ. Gender influence on the number of roots and root canal system configuration in human permanent teeth of a Portuguese subpopulation. Quintessence Int 2018; 49: 103–111.
- João Nogueira Leal Silva E, Nejaim Y, Haiter-Neto F. Evaluation of root canal configuration of maxillary and mandibular anterior teeth using cone beam computed tomography: An in-vivo study. Quintessence Int 2016; 47:19-24.
- Candeiro GTM, Monteiro Dodt Teixeira IM, Olimpio Barbosa DA, Vivacqua-Gomes N, Alves FRF. Vertucci's Root canal configuration of 14,413 mandibular anterior teeth in a brazilian population: a prevalence study using cone-beam computed tomography. J Endod 2021; 47: 404–408.
- Mahmood Talabani R. Assessment of root canal morphology of mandibular permanent anterior teeth in an Iraqi subpopulation by cone-beam computed tomography. J Dent Sci 2021; 16: 1182–1190.
- Wolf TG, Anderegg AL, Haberthür D, Khoma OZ, Schumann S, Boemke N et al. Internal morphology of 101 mandibular canines of a Swiss-German population by means of micro-CT: An ex vivo study. Sci Rep 2021; 11: 21281.
- Alshayban M, Abughosh T, Almalki W, Alrasheed M. Cone-beam computed tomographic evaluation of root canal morphology of mandibular anterior teeth in a Saudi subpopulation, retrospective In-Vivo study. Saudi Dent J 2022; 34: 390–396.
- Mirza MB. Evaluation of root and canal morphologies of permanent canines in a Saudi Arabian sub population using cone-beam computed tomography. J Dent Sci 2022; 17: 1626–1633.

(3198) E.D.J. Vol. 69, No. 4

- Abdulaziz S. Almatra, Ammar K. Alhazmi, Khalid A. Alshahrani, Wahdan M.A. Elkwatehy. Root morphology of mandibular anterior teeth in mecca city population. Int J Dentistry Oral Sci. 2021; 8:5146-5151.
- Karobari MI, Noorani TY, Halim MS, Ahmed HMA. Root and canal morphology of the anterior permanent dentition in Malaysian population using two classification systems: A CBCT clinical study. Aust Endod J 2021; 47: 202–216.
- 35. Estrela C, Bueno MR, Couto GS, Rabelo LEG, Alencar AHG, Silva RG et al. Study of root canal anatomy in human permanent teeth in a subpopulation of Brazil's center region using cone-beam computed tomography -Part 1. Braz Dent J 2015; 26: 530–536.
- Beshkenadze E and CN. Anatomo-morphological features of the root canal system in Georgian population - Conebeam computed tomography study. . Georgian Med News 2015;247: 7–14.
- Sroczyk-Jaszczyńska M, Kołecki J, Lipski M, Puciło M, Wilk G, Falkowski A et al. A study of the symmetry of roots and root canal morphology in mandibular anterior teeth using cone-beam computed tomographic imaging in a Polish population. Folia Morphologica (Poland) 2019; 74: 835–844.
- Popovic M, Papic M, Zivanovic S, Acovic A, Loncarevic S, Ristic V et al. Cone beam computed tomography study of the root canal morphology of mandibular anterior teeth in Serbian population. Ser J Exp Clin Res 2018; 19: 27–34.

- Goran A, Rofoo F. Canal configurations of mandibular anterior teeth in Erbil city by CBCT. Erbil Dent J 2020; 3: 54–61.
- Doumani M, Habib A, Alhalak A, Al-Nahlawi T, Al Hussain F, Alanazi S. Root canal morphology of mandibular canines in the Syrian population: a CBCT assessment. J Family Med Prim Care 2020; 9: 552-555.
- 41. Somalinga Amardeep N, Raghu S, Natanasabapathy V. Root canal morphology of permanent maxillary and mandibular canines in Indian population using cone beam computed tomography. Anat Res Int 2014; 2014: 1–7.
- 42. Almohaimede AA, Alqahtani AA, Alhatlani NM, Alsaloom NS, Alqahtani SA. Interpretation of root canal anatomy of maxillary and mandibular permanent canines in Saudi subpopulation: a cone-beam computed tomography (CBCT) Study. Int J Dent 2021;12: 5574512.
- El-Messiry H, Abd ElHameed M. Root and root canal morphology of permanent mandibular anterior teeth in a sample of Egyptian Population. Egypt Dent J 2021; 67: 3203–3209.
- 44. Basha S. Evaluation of root canal configuration of permanent mandibular anterior teeth in Egyptian subpopulation: a cone beam computed tomography study. Egypt Dent J 2018; 64: 1283–1291.
- 45. American Association of Endodontists position statement. AAE/AAOMR joint position statement – use of cone beam computed tomography in Endodontics. 2016.